AIS Penr (877) 727-6800

www.antechimagingservices.com

Owner's Copy

PennHIP Report

Referring Veterinarian: Dr Karen Taylor	Clinic Name: Animal Medical Center of Brooksville
Email: reception@animal-medical- center.com	Clinic Address: 22273 Cortez Blvd
	Brooksville, FL 34601
	Phone: (352) 796-7559
	Fax:(352) 796-1230

Patient Information

Client: Warfel, Richard	Tattoo Num:
Patient Name: Leta	Patient ID: 4387
Reg. Name: Tramin Leto	Registration Num: ss25638601
PennHIP Num: 157906	Microchip Num: 900085000160005
Species: Canine	Breed: GOLDEN RETRIEVER
Date of Birth: 08 Dec 2018	Age: 30 months
Sex: Female	Weight: 74.6 lbs/33.8 kgs
Date of Study: 04 Jun 2021	Date Submitted: 04 Jun 2021
Date of Report: 08 Jun 2021	

Findings

Distraction Index (DI): Right DI = 0.37, Left DI = 0.46.

Osteoarthritis (OA): No radiographic evidence of OA for either hip.

Cavitation/Other Findings: No cavitation present.

Interpretation

Distraction Index (DI): The laxity ranking is based on the hip with the greater laxity (larger DI). In this case the DI used is 0.46.

OA Risk Category: The DI is between 0.31 and 0.49. This patient is at mild risk for hip OA. **Distraction Index Chart:**

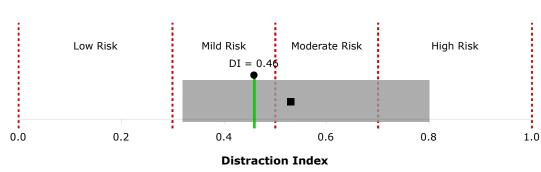

BREED STATISTICS: This interpretation is based on a cross-section of 22560 canine patients of the GOLDEN RETRIEVER breed in the AIS PennHIP database. The gray strip represents the central 90% range of DIs (0.32 - 0.80) for the breed. The breed average DI is 0.53 (solid square). The patient DI is the solid circle (0.46).

GOLDEN RETRIEVER

Report Viewer

SUMMARY: The degree of laxity (DI = 0.46) falls within the central 90% range of DIs for the breed. This amount of hip laxity places the hip at a mild risk to develop hip OA. **No radiographic evidence of OA for either hip.**